





Effects of varying thickness, processing and fixation time on formalin fixed surgical specimens

Antonio C, Varsani U, Naemi T, Bobrowski K, Richardson L, Taggart G and Myint E

Douglass Hanly Moir Pathology, 14 Giffnock Avenue, Macquarie Park 2113

Introduction

Proper fixation and processing time are vital in diagnosing surgical specimens from small biopsies, fatty tissue, fibrous tissue, skin, mucosal tissues, bone and others. This poster demonstrates the importance of proper fixation and processing time with fatty tissue (breast) and non-fatty tissue (fallopian tube).

Method and materials

Breast

- Fatty breast tissue is fixed with 10% neutral buffered formalin.
- Varying thicknesses of the breast tissue are cut and are processed on the 12 hour processing run.
- Processed fatty breast tissues are embedded and standard 3µm H&E sections are performed on the tissues.

Fallopian tube

- •Fallopian tube is fixed with 10% neutral buffered formalin.
- Sections of the fallopian tube are taken and are processed on the 1 hour, 6 hour and 12 hour processing run.
- Processed fallopian tube tissues are embedded and standard 3µm H&E sections are performed on the tissues.

For both tissues, 10% neutral buffered formalin supplied from Muraben lab was used for fixation, routine processing time is performed according to the Leica Peloris rapid tissue processor machine, Leica Paraplast surgical wax was used for embedding the tissues and routine H&E is performed according to the Olympus Tissue-Tek Prisma staining machine.

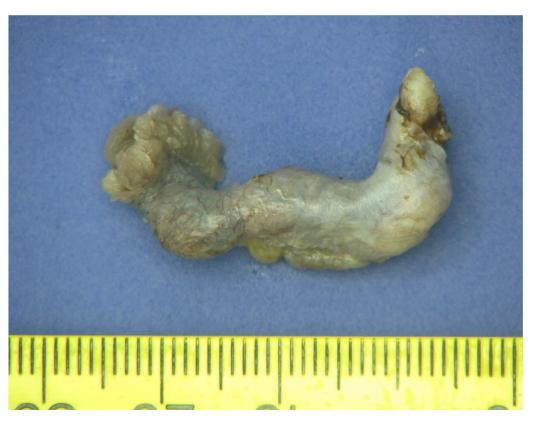

Fallopian tube

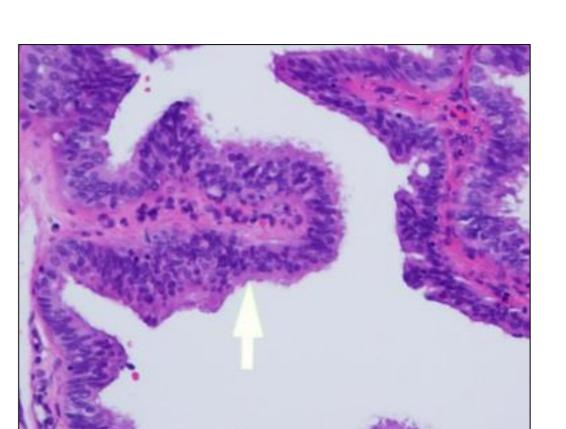

I hour processing time. 200x magnification



Cross section of fallopian tube

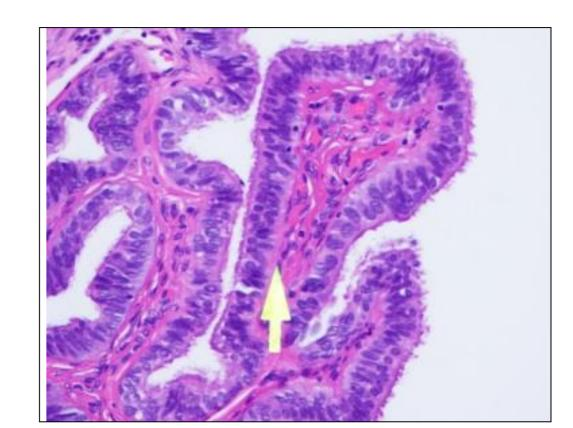

6 hours processing time. 200x magnification

Discussion

Proper fixation (with the best fixation reagents, optimal time and with the specimen sliced to allow penetration of reagent) and optimal processing by quality machines will give the best sections for histologic diagnosis. If the tissue is not adequately fixed or processed the following problems will occur:

- Sectioning with microtome will give scarring, distorted and disrupted sections.
- H&E staining will not provide nuclear and cytoplasmic details.
- Special stains will not stain appropriate tissues.
- IHC staining will give either false positive or negative results.

Thick fatty sections tend to be more under processed compared to smaller surgical tissues due to the lack of fixation and processing time given. Multiple text books and other literature have repeatedly claimed the importance of fixation and processing. However, we have repeatedly used the above exercise to optimise surgical specimens in fixation and processing to give the best sections possible for histologic diagnosis, which is vital for our patients.

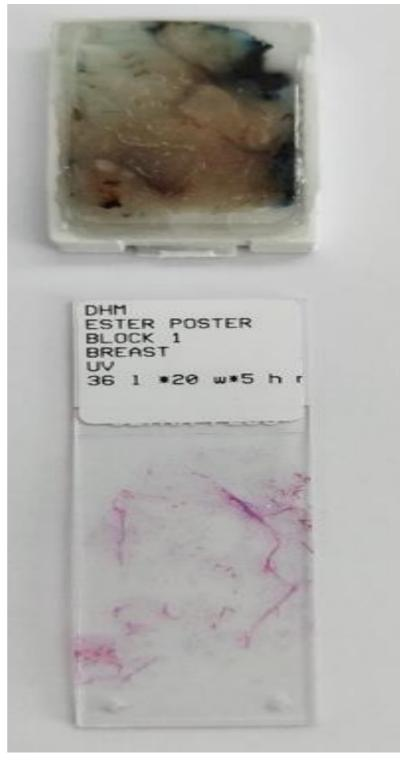

Fatty breast tissue appearance of 5mm thickness tissue



Fatty breast tissue slide appearance of 1mm thickness tissue

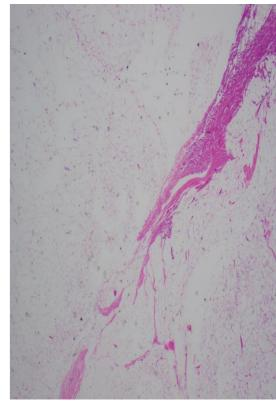

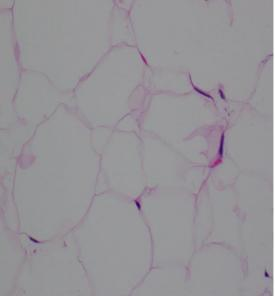

High and low magnification histological stained fatty breast tissue appearance for 5mm and 2mm thickness

Conclusion

Breast

The best section is the 1mm thickness, which fits exactly in the mould. The details of peripherally placed nuclei, complete cell membranes and fibrous bands are best seen.

Fallopian tube

The 6 hour run provides a clearer microscopic view of cell details, such as cilia from the cuboidal to short columnar cells.

References

Carson FL. Histotechnology. 2nd ed. Chicago: ASP Press, 2007

Hopwood D. Fixation and fixatives. In Bancroft J and Stevens A eds. Theory and practice of Histological techniques. New York: Churchill Livingstone, 1996

Clayden ED. Practical Sectioning and staining. Edinburgh: Churchill Livingstone, 1971

Rcpa.edu.au. (2016). Fixation of Tissues. [online] Available at: https://www.rcpa.edu.au/getattachment/b4ce48c1-6392-4993-947f-318c1add45da/Fixation-of-Tissues.aspx [Accessed 23 Oct. 2017]. Chatterjee, S. (2014). Artefacts in histopathology. [online] Journal of Oral Pathology. Available at: https://www.ncbi.nlm.nih.gov/pmc/articles/PMC4211218/ [Accessed 22 Nov. 2017].



